

ONCOLOGY

A vessel sealing system can help reduce the risk of postoperative complications after tumour resection in the medial thigh

Aims

The risk of postoperative complications after resection of soft-tissue sarcoma in the medial thigh is higher than in other locations. This study investigated whether a vessel sealing system (VSS) could help reduce the risk of postoperative complications after wide resection of soft-tissue sarcoma in the medial thigh.

Methods

Of 285 patients who underwent wide resection for soft-tissue sarcoma between 2014 and 2021 at our institution, 78 patients with tumours in the medial thigh were extracted from our database. Information on clinicopathological characteristics, preoperative treatment, surgical treatment (use of VSS, blood loss volume, operating time), and postoperative course (complications, postoperative haemoglobin changes, total drainage volume, and drainage and hospitalization durations) were obtained from medical records. We statistically compared clinical outcomes between patients whose surgery did or did not use VSS (VSS and non-VSS groups, respectively).

Results

There were 24 patients in the VSS group and 54 in the non-VSS group. There were no significant differences between the two groups in terms of clinicopathological background. The total drainage volume in the VSS group was significantly less than that in the non-VSS group (1,176 ml vs 3,114 ml; p = 0.018). Moreover, the drainage and hospitalization durations were significantly shorter in the VSS group compared to the non-VSS group (p = 0.017 and p = 0.024, respectively).

Conclusion

Our results suggest that use of VSS can help reduce the risk of postoperative complications after wide resection of soft-tissue sarcoma in the medial thigh.

Cite this article: Bone Jt Open 2023;4-6:442-446.

Keywords: Sarcoma, Seroma, Vessel sealing system

Introduction

Complete tumour resection with a wide surgical margin is a mainstay of treatment for soft-tissue sarcoma (STS), though the complication rate after wide resection of STS has been reported to range from 36% to 50%.¹⁻³ Notably, patients who undergo wide resection of STS in the medial thigh (an adductor compartment of the thigh) have more frequent complications than those with STS in other locations.^{2,4} Moore et al⁵ reported

that because part of the lymphatic drainage system of the lower limb is located in the adductor compartment of the thigh, significant wound complications in patients with STS usually occur in this region. Therefore, some of these patients suffer from seroma, lymphedema, or wound complications such as a surgical site infection or a disruption of sutured tissue that require reoperation.

LigaSure (Medtronic, USA) is a vessel sealing system (VSS) that can seal small

Y. Toda, S. Iwata, E. Kobayashi, K. Ogura, S. Osaki, S. Fukushima, M. Mawatari, A. Kawai

From National Cancer Center Hospital, Tokyo, Japan

Correspondence should be sent to

doi: 10.1302/2633-1462.46.BJO-

Bone It Open 2023;4-6:442-446.

Shintaro Iwata; email:

shiwata@ncc.go.jp

2023-0037.R1

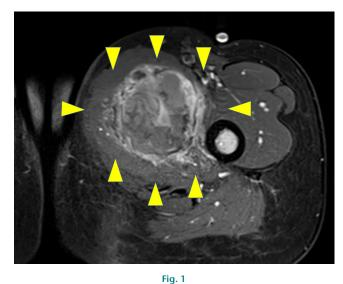

Representative images of soft-tissue sarcoma arising in the medial thigh. Gadolinium-enhanced T1-weighted axial MRI images.

vessels and lymphatic ducts by denaturing the proteins of surrounding connective tissue. This device can help reduce the risk of postoperative complications after the resection of various malignancies in the medial thigh.⁶ It is particularly widely used in abdominal laparoscopic surgeries, and has been reported to reduce intraoperative blood loss and operating time.7 Although VSS has been commonly used in gastrointestinal surgery, it has been thought to be challenging to implement in open surgeries because of thermal injury.8 In recent years, reports have shown its usefulness for non-abdominal surgeries, such as thyroid surgery^{9,10} and plastic surgery.¹¹ The use of VSS is increasing in orthopaedic oncology surgery, although there are still few case series and case reports on its effectiveness.^{8,12–14} Prior to this study, it was unclear if VSS could reduce the complications caused by wide resection of STS arising in the medial thigh. Thus, we investigated this question by performing this retrospective study.

Methods

Patients. We enrolled patients with STS arising in the medial thigh who underwent definitive wide-margin resection at our hospital from 2014 to 2021. All surgeries were performed by our experienced bone and soft-tissue tumour surgeons.

Intermediate tumours, such as solitary fibrous tumour and dermatofibrosarcoma protuberans, were included if the patients underwent wide resection. Individuals who received unplanned surgery for the primary lesion and then underwent additional definitive surgery at our hospital were also included. The medial thigh was defined as the adductor compartment of the thigh based on T2-weighted or gadolinium-enhanced T1-weighted axial MRI images (Figure 1). We excluded patients with

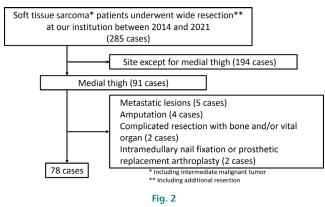

443

Flowchart of patient selection in this study.

1) metastatic disease, 2) prior amputation, 3) additional resection of bone and/or neurovascular structures, and 4) intramedullary nail fixation or prosthetic arthroplasty. Patient- and treatment-related variables. We identified 285 patients with STS of the thigh who underwent definitive surgery at our hospital. In total, 78 patients, comprising 46 men and 32 women, met the eligibility criteria and were enrolled in this study. A flowchart of patient selection is shown in Figure 2. Information on clinicopathological characteristics, preoperative treatment, surgical treatment (VSS use, blood loss volume, operating time), and postoperative course (complications, postoperative haemoglobin changes, total drainage volume, drainage duration, and length of hospital stay) were obtained from medical records. In all cases, we removed the drainage tube when the daily drainage volume was below 100 ml. Hospitalization duration was defined as the period between the day of operation and the day of hospital discharge. Surgical complications - specifically seroma, lymphorrhea, and infection - were evaluated based on the Common Terminology Criteria for Adverse Events (CTCAE), version 5.0.15

Statistical analysis. We used the Wilcoxon test for quantitative variables and chi-squared test to compare pairs of continuous and categorical variables, respectively. Statistical significance was defined as p < 0.05. Data analysis was performed using the JMP statistical software package (version 14.0.0; SAS Institute Inc., USA).

Results

The most common histological STS subtypes were myxofibrosarcoma (n = 21), followed by myxoid liposarcoma and undifferentiated pleomorphic sarcoma. As for comorbidities, 30 patients (38%) were diagnosed as obese (BMI > 25 kg/m²), and seven (9%) were receiving treatment for diabetes mellitus. During the study period, 12 patients received surgery for recurrent disease, and ten underwent wide resection after previously having had unplanned surgery. Creation of a musculocutaneous flap was performed after tumour resection in 28 patients,

Variable	VSS group	Non-VSS group	p-value
Total, n	24	54	
Mean age, yrs (SD)	56.2 (3.2)	57.4 (2.1)	0.742*
Sex (male), n (%)	12 (50)	34 (62)	0.325†
Mean BMI, kg/m ² (SD)	23.0 (0.7)	24.5 (0.5)	0.111*
Mean tumour size, cm (SD)	8.5 (1.0)	9.1 (0.6)	0.599*
Diabetic patients on			
medication, n (%)	2 (8)	5 (9)	1.000†
Additional resection, n (%)	5 (21)	5 (9)	0.269†
Recurrent lesion, n (%)	3 (13)	9 (17)	0.745†
Reconstruction, n (%)			
Major vessel reconstruction	5 (21)	16 (30)	0.582†
Musculocutaneous flap	10 (42)	18 (33)	0.610†
Preoperative treatment,			
n (%)			
Chemotherapy	6 (25)	12 (22)	0.778†
Radiotherapy	9 (38)	11 (20)	0.159†

 Table I. Comparison of clinical characteristics between vessel sealing system and non-vessel sealing system groups.

*Wilcoxon test for quantitative variables.

†Chi-squared test.

DM, diabetes mellitus; SD, standard deviation; VSS, vessel sealing system.

while 21 patients underwent major vessel reconstruction. A total of 18 and 20 patients received preoperative chemotherapy and/or radiotherapy, respectively. There were 24 patients in the VSS group and 54 in the non-VSS group. The two groups showed no significant differences in clinicopathological backgrounds (Table I).

The operating time was almost identical in the VSS and non-VSS groups. The estimated blood loss during surgery was non-significantly lower in the VSS group than in the non-VSS group (258.0 ml (SD 101.1) vs 370.3 ml (SD 67.4); p = 0.837, Wilcoxon test for quantitative variables; Table II). The total drainage volume in the VSS group was significantly lower than that in the non-VSS group (1,176 ml vs 3,114 ml; p = 0.018, Table II). Moreover, the drainage and hospitalization durations in the VSS group were significantly shorter than those in the non-VSS group (10.2 days (SD 1.5) vs 14.8 days (SD 1.0); p = 0.017; and 20.4 days (SD 2.8) vs 27.1 days (SD 1.8); p = 0.024, respectively, Table II) Finally, the incidences of grade 3/4 complications (specifically seroma, lymphorrhea, and infection) were non-significantly lower in the VSS group than in the non-VSS group.

Discussion

In the current study, we retrospectively reviewed the clinicopathological features and peri- and intraoperative findings of 78 patients at our hospital who were treated for STS arising in the medial thigh. We aimed to determine whether the use of VSS would reduce surgery-related complications such as intra- and postoperative haemorrhage, durations of drainage and hospitalization, and surgery-related complications. Our results demonstrated that the use of VSS was significantly correlated

 Table II. Comparison of clinical outcomes between the vessel sealing system and non-vessel sealing system groups.

Variable	VSS group	Non-VSS group	p-value
Total, n	24	54	
Mean operating time, mins (SD)	299.1 (32.7)	295.3 (21.8)	1.000*
Mean blood loss (SD)			
Intraoperative (ml)	258.0 (101.1)	370.3 (67.4)	0.837*
⊿Hb (Preop to POD1, g/dl)	2.1 (0.3)	2.1 (0.2)	0.791*
Continuous suction drainage			
Mean total volume, ml (SD)	1,176.1 (686.5)	3,114.5 (457.6)	0.018*
Mean duration, days (SD)	10.2 (1.5)	14.8 (1.0)	0.017*
Mean hospitalization, days (SD)	20.4 (2.8)	27.1 (1.8)	0.024*
Complication (CTCAE grade 3 or 4), n (%)	3 (12)	13 (24)	0.364†
Lymphorrhea, n (%)	2 (8)	8 (15)	0.715†
Seroma, n (%)	1 (4)	7 (13)	0.423†
Infection, n (%)	2 (8)	10 (19)	0.324†
Operation due to infection, n (%)	0 (0)	6 (11)	0.169†

*Wilcoxon test for quantitative variables.

†Chi-squared test.

Hb, haemoglobin; ⊿Hb, changes in haemoglobin concentration; POD, postoperative day; SD, standard deviation; VSS, vessel sealing system.

with shorter durations of total drainage, continuous suction drainage, and hospitalization. On the other hand, the use of VSS did not affect intraoperative blood loss or operating time.

Two previous studies examined the usefulness of VSS in STS surgery. Levine et al⁸ performed a case-matched analysis of 142 patients (VSS: 51 patients) with STS arising in any part of body. They reported that the use of VSS reduced haemoglobin reduction and the incidence of intraoperative haemorrhage. However, there were no significant differences between the VSS and non-VSS groups regarding adverse postoperative surgical complications. Shimada et al¹² performed a retrospective study of patients with STS arising only in the lower limb and buttocks. A total of 35 patients were assigned to VSS and non-VSS groups using propensity score matching. The authors reported significantly less intraoperative bleeding but a longer operating time in the VSS group than in the non-VSS group. While these two studies showed that blood loss was significantly lower in the VSS group than in the non-VSS group, our study identified no significant difference in intraoperative blood loss between the two groups. This discrepancy could result from differences in patient characteristics between the studies. The two aforementioned studies used case-matched analysis or propensity score matching analysis to reduce selection bias, while we only included patients with STS in the medial thigh, a location associated with higher complication rates. Contrary to our expectations, intraoperative blood loss in this study was relatively low in both the VSS and non-VSS groups, which may be why the betweengroup difference was not significant.

As mentioned above, our study showed that the use of VSS decreased both drainage and hospitalization durations. Because the lymphatic drainage system is well developed in the medial thigh, this location may be associated with a high risk of complications related to lymphatic drainage. In other malignancies such as breast cancer, skin cancer, and vulvar cancer, studies have investigated the usefulness of VSS for lymphadenectomy associated with axillary and ilioinguinal lesions.¹⁶⁻²¹ They reported that the use of VSS reduced total drainage volume and shortened the durations of continuous suction drainage and hospitalization,^{16,18–20} findings that are consistent with those of our study. Moreover, the use of VSS was shown to reduce the rate of complications.^{20,21} Although the incidence of postoperative complication such as seroma, lymphorrhea, and infection, were not reduced by VSS use in our study, we believe that they may have been lower if our sample size was larger. Since VSS is beneficial for lymphatic sealing when dissecting or ligating the adipose tissues rich in lymph vessels, the use of VSS for the resection of STSs arising in the welldeveloped lymphatic drainage system, including not only the medial thigh but also the axillary or ilioinguinal regions, can reduce the rate of lymphatic complications.

Previous literature did not mention whether introducing VSS into the surgery could reduce the total cost of the treatment for the patients.^{22,23} Although our study showed that the use of the VSS reduced the length of hospitalization after the surgery, it is difficult to demonstrate that the use of the VSS could contribute to the reduction in total healthcare costs. In Japan, VSS has been covered by insurance for surgery for malignant bone and soft-tissue tumours since 2018. The expected increase in the use of VSS for malignant bone and soft-tissue tumours would need further study regarding cost-effectiveness.

The primary limitations of our study are its retrospective design and the relatively small number of patients. However, enrolling only patients with STS of the medial thigh homogenized the target population. Therefore, this study demonstrates the usefulness of VSS during the resection of STS arising in this location. Further studies, including prospective randomized clinical studies, are needed.

In summary, the use of VSS in surgery for STS arising in the medial thigh reduced the total drainage volume and shortened the duration of continuous suction drainage and hospitalization.



Take home message

 A vessel sealing system reduced the total drainage
 volume, the duration of continuous drainage suction, and hospitalization.

Vessel sealing system may be effective in reducing postoperative surgical-related complications. The lymphatic drainage system of the thigh is well developed in the adductor compartment.
A vessel sealing system is recommended for wide resection of soft-tissue sarcoma in the medial thigh.

References

- Pradhan A, Cheung YC, Grimer RJ, et al. Does the method of treatment affect the outcome in soft-tissue sarcomas of the adductor compartment? *J Bone Joint Surg Br.* 2006;88-B(11):1480–1486.
- Kito M, Ae K, Koyanagi H, et al. Risk factor for wound complications following wide resection of soft tissue sarcoma in the adductor compartment of the thigh. Jpn J Clin Oncol. 2019;49(10):932–937.
- 3. Pierazzi DM, Pica Alfieri E, Cuomo R. Ligasure. J Invest Surg. 2022;35(3):659–666.
- 4. Nakamura T, Nakamura K, Hagi T, Asanuma K, Sudo A. Soft tissue sarcoma at the adductor compartment of the thigh may have a greater risk of tumor-associated events and wound complications. J Orthop Surg (Hong Kong). 2019;27(2):2309499019840813.
- Moore J, Isler M, Barry J, Mottard S. Major wound complication risk factors following soft tissue sarcoma resection. *Eur J Surg Oncol.* 2014;40(12):1671–1676.
- Heniford BT, Matthews BD, Sing RF, Backus C, Pratt B, Greene FL. Initial results with an electrothermal bipolar vessel sealer. Surg Endosc. 2001;15(8):799–801.
- Janssen PF, Brölmann HAM, van Kesteren PJM, et al. Perioperative outcomes using LigaSure compared with conventional bipolar instruments in laparoscopic hysterectomy: a randomised controlled trial. *BJOG*. 2011;118(13):1568–1575.
- Levine NL, Zhang Y, Hoang BH, et al. LigaSure use decreases intraoperative blood loss volume and blood transfusion volume in sarcoma surgery. J Am Acad Orthop Surg. 2019;27(22):841–847.
- Luo Y, Li X, Dong J, Sun W. A comparison of surgical outcomes and complications between hemostatic devices for thyroid surgery: A network meta-analysis. *Eur Arch Otorhinolaryngol.* 2017;274(3):1269–1278.
- Vidal O, Saavedra-Perez D, Valentini M, Astudillo E, Fernández-Cruz L, García-Valdecasas JC. Surgical outcomes of total thyroidectomy using the LigaSure. Int J Surg. 2017;37:8–12. e-pub ahead of print 2016/08/28.
- Wu P, Elswick SM, Arkhavan A, et al. Risk factors for lymphedema after thigh sarcoma resection and reconstruction. *Plast Reconstr Surg Glob Open.* 2020;8(7):e2912.
- Shimada E, Matsumoto Y, Endo M. Clinical benefits of vessel sealing system (LigaSure[™]) during surgery for soft tissue sarcoma: a propensity score matching analysis. Jpn J Clin Oncol. 2021;51(8):1242–1247.
- Konno E, Kishi K. Use of the LigaSure™ vessel sealing system in neurofibroma excision to control postoperative bleeding. J Plast Reconstr Aesthet Surg. 2012;65(6):814–817.
- Hoshi M, leguchi M, Taguchi S, Yamasaki S. A case report of surgical debulking for a huge mass of elephantiasis neuromatosa. *Rare Tumors*. 2009;1(1):e11.
- 15. US Department of Health and Human Services. Common Terminology Criteria for Adverse Events (CTCAE) Version 5. November 27, 2017. https://ctep.cancer.gov/ protocoldevelopment/electronic_applications/docs/ctcae_v5_quick_reference_5x7. pdf (date last accessed 22 May 2023).
- Cortadellas T, Córdoba O, Espinosa-Bravo M, et al. Electrothermal bipolar vessel sealing system in axillary dissection: a prospective randomized clinical study. *Int J Surg.* 2011;9(8):636–640.
- Nespoli L, Antolini L, Stucchi C, Nespoli A, Valsecchi MG, Gianotti L. Axillary lymphadenectomy for breast cancer. A randomized controlled trial comparing a bipolar vessel sealing system to the conventional technique. *Breast.* 2012;21(6):739–745.
- Tukenmez M, Agcaoglu O, Aksakal N, et al. The use of Ligasure vessel sealing system in axillary dissection; effect on seroma formation. *Chirurgia (Bucur)*. 2014;109(5):620–625.
- Inoue Y, Yamashita N, Ueo H. Small jaw in axillary lymph node dissection in patients with breast cancer. *Anticancer Res.* 2018;38(4):2359–2362.
- Umeda Y, Teramoto Y, Asami Y. Comparison of surgical morbidities between LigaSure. J Dermatol. 2022;49(10):1020–1026.
- Pouwer A-F, Arts HJ, Koopmans CM, IntHout J, Pijnenborg JMA, de Hullu JA. Reduced morbidity by using LigaSure compared to conventional inguinofemoral

lymphadenectomy in vulvar cancer patients: A randomized controlled trial. Surg Oncol. 2020;35:149-155.

- 22. Cortadellas T, Córdoba O, Espinosa-Bravo M, et al. Electrothermal bipolar vessel sealing system in axillary dissection: a prospective randomized clinical study. Int J Surg. 2011;9(8):636-640.
- 23. Antonio M, Pietra T, Domenico L, et al. Does LigaSure reduce fluid drainage in axillary dissection? A randomized prospective clinical trial. Ecancermedicalscience. 2007:1:61

Author information:

- Y. Toda, MD, PhD, Clinical Fellow, Department of Musculoskeletal Oncology and Re-Abilitation, National Cancer Center Japan, Tokyo, Japan; Department of Orthopedic Surgery, Saga University Faculty of Medicine Graduate School of Medical Sciences, Saga, Japan.
- S. Iwata, MD, PhD, Assistant Chief
- E. Kobayashi, MD, PhD, Assistant Chief
 K. Ogura, MD, PhD, Assistant Chief

- S. Osaki, MD, PhD, Attending Surgeon S. Fukushima, MD, PhD, Attending Surgeon A. Kawai, MD, PhD, Department Chief
- Department of Musculoskeletal Oncology and Rehabilitation, National Cancer Center Japan, Tokyo, Japan. M. Mawatari, MD, PhD, Professor, Department of Orthopedic Surgery, Saga
- University Faculty of Medicine Graduate School of Medical Sciences, Saga, Japan.

Author contributions:

- Y. Toda: Conceptualization, Methodology, Investigation, Data curation, Formal analysis, Writing - original draft.
- S. Iwata: Project administration, Conceptualization, Methodology, Writing review & editing.
- E. Kobayashi: Data curation, Formal analysis, Writing review & editing.

- K. Ogura: Data curation, Formal analysis, Writing review & editing.
 S. Osaki: Osaki: Data curation, Formal analysis, Writing review & editing.
- S. Fukushima: Data curation, Formal analysis, Writing review & editing.
 M. Mawatari: Project administration, Conceptualization, Writing review & editing.
- A. Kawai: Project administration, Conceptualization, Methodology, Writing review & editing.

Funding statement:

The authors received no financial or material support for the research, authorship, and/or publication of this article.

Data sharing:

The datasets generated and analyzed in the current study are not publicly available due to data protection regulations. Access to data is limited to the researchers who have obtained permission for data processing. Further inquiries can be made to the corresponding author.

Acknowledgements: The English used in this manuscript was revised by Zenis (https://www.zenis.co.jp/ editing/index.html).

Ethical review statement:

This study was designed as a single-institution, retrospective study and was approved by our hospital's institutional review board (2017-336). The study was con-ducted in agreement with the Declaration of Helsinki.

Open access funding:

The open access fee for this study was funded by research income and H29 Conference participation fee subsidies (09000102).

© 2023 Author(s) et al. This is an open-access article distributed under the terms of the Creative Commons Attribution Non-Commercial No Derivatives (CC BY-NC-ND 4.0) licence, which permits the copying and redistribution of the work only, and provided the original author and source are credited. See https://creativecommons.org/licenses/ by-nc-nd/4.0/